

1/29

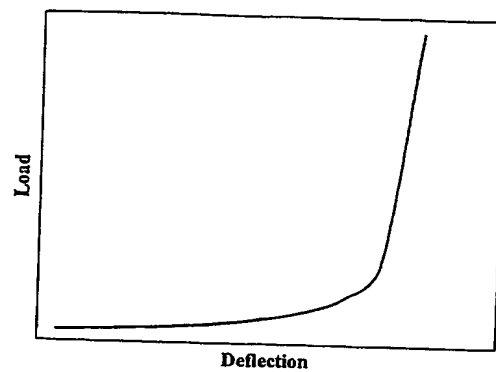

Fig. 1

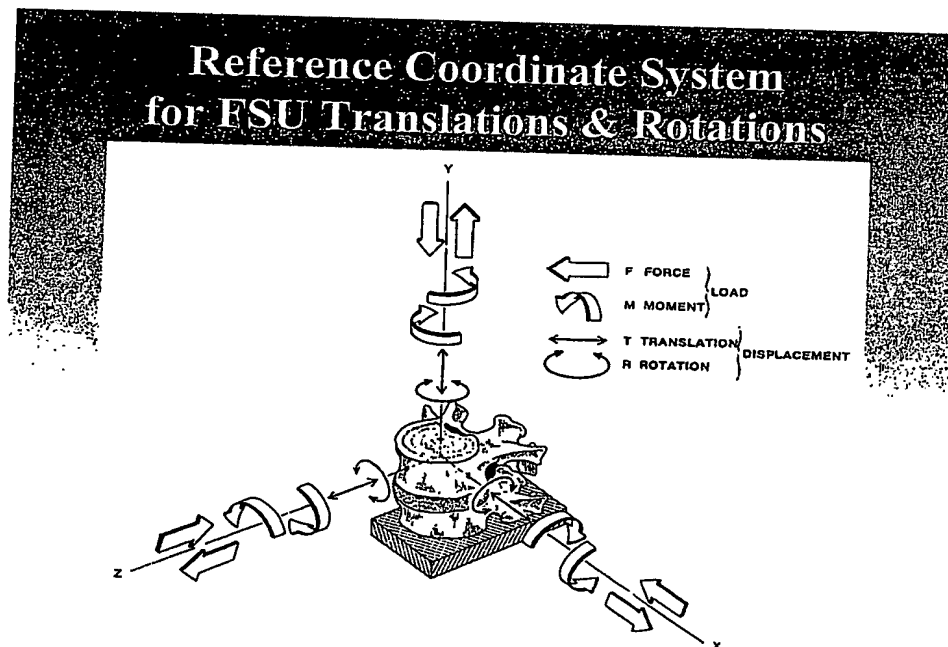

Fig. 2

y-z: sagittal plane
 x-z: transverse plane
 x-y: frontal plane

z axis: anterior-posterior direction
 x axis: lateral-medial direction
 y axis: cephalad-caudal direction

Figure 3

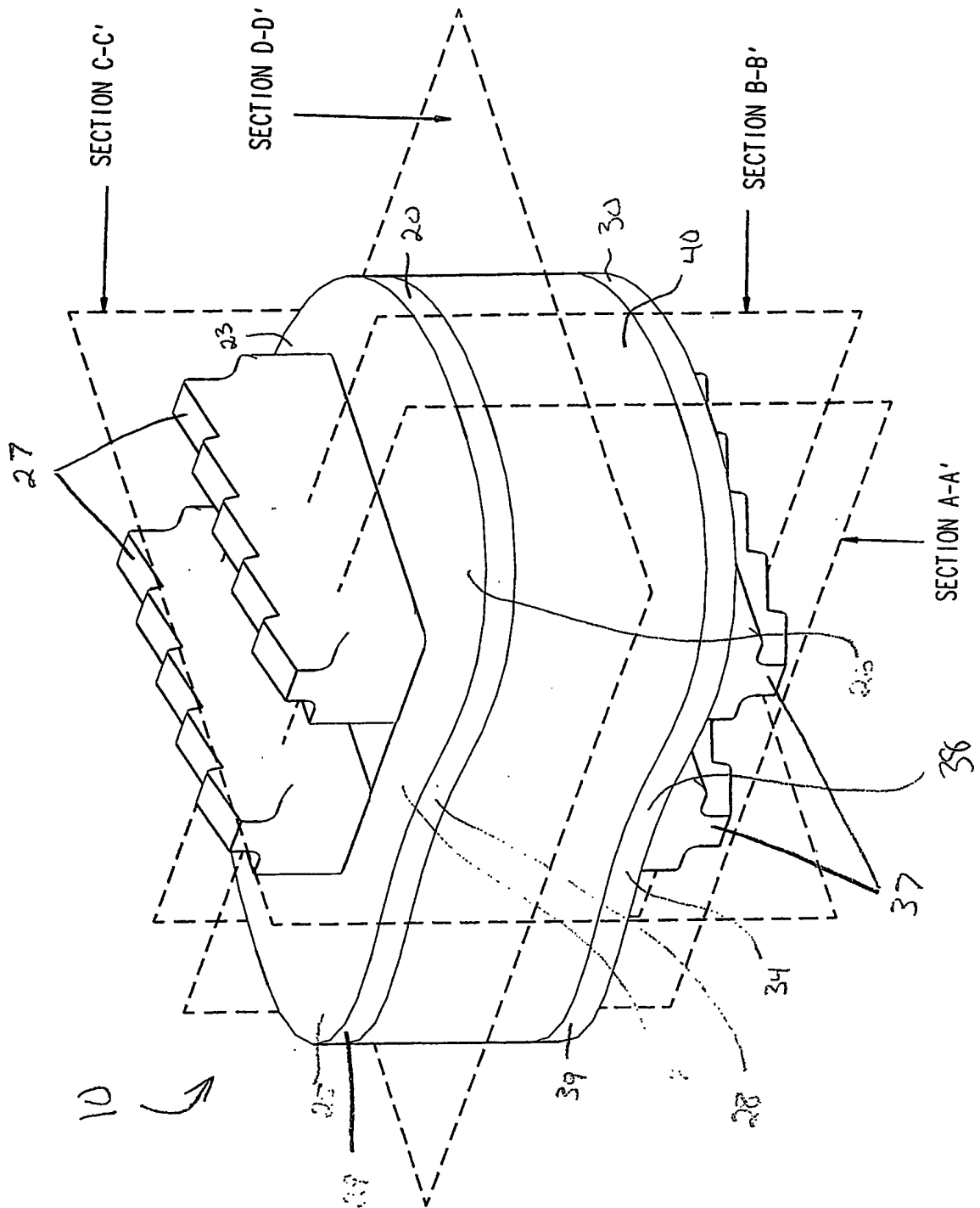

Figure 3a

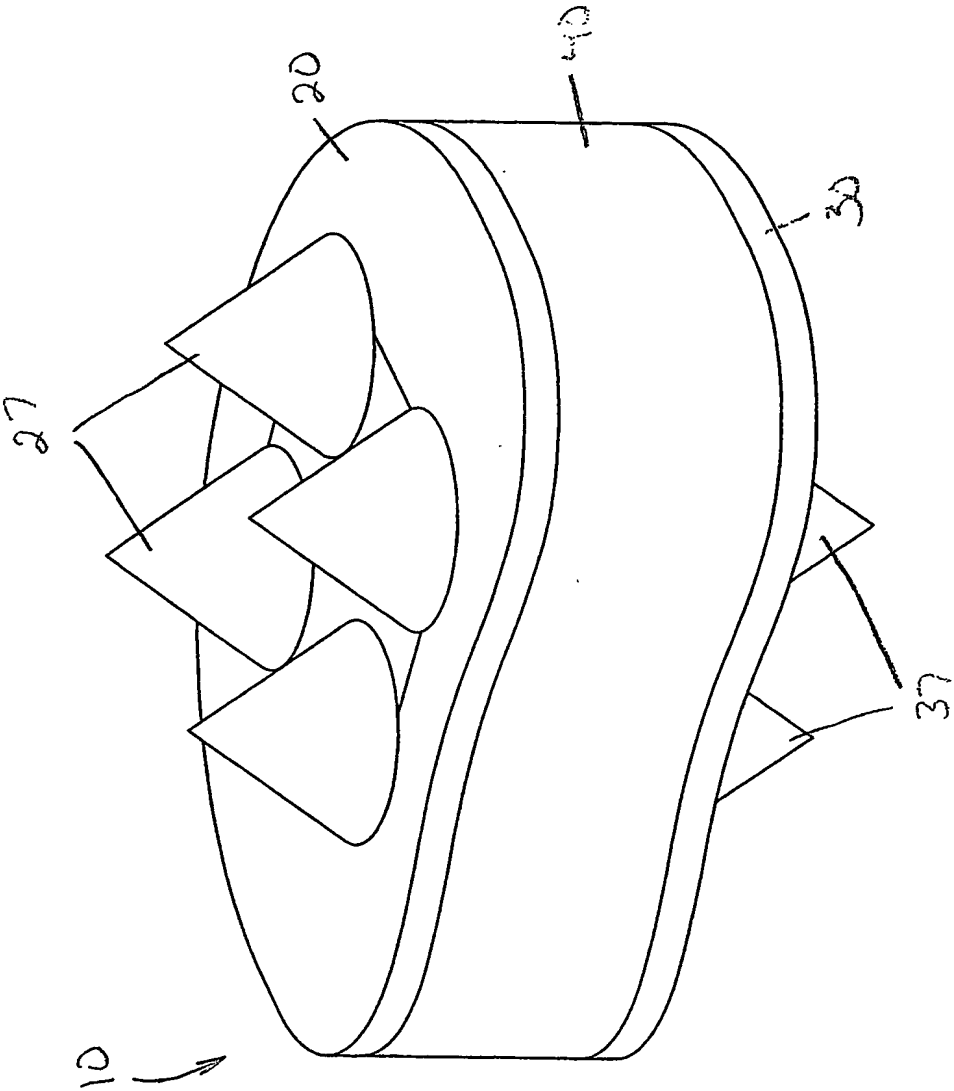

Figure 3b

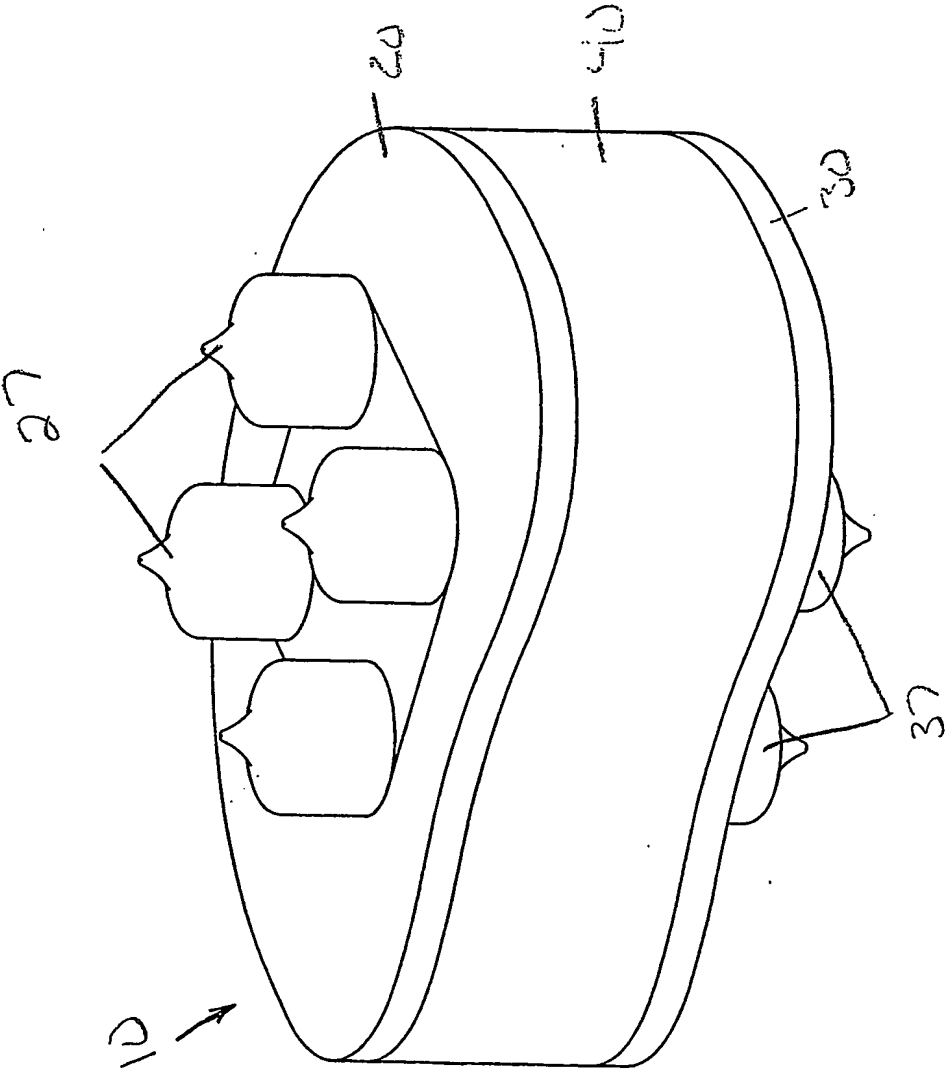

Figure 3c



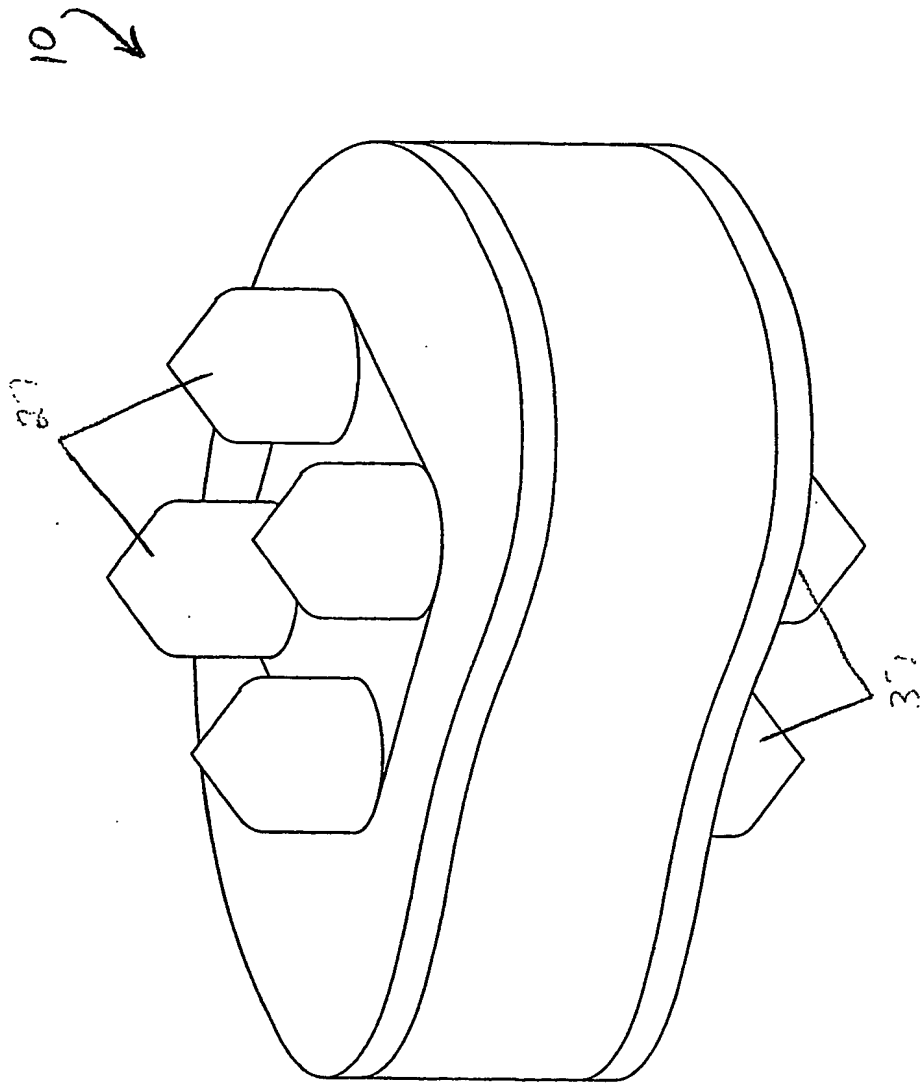

6/29



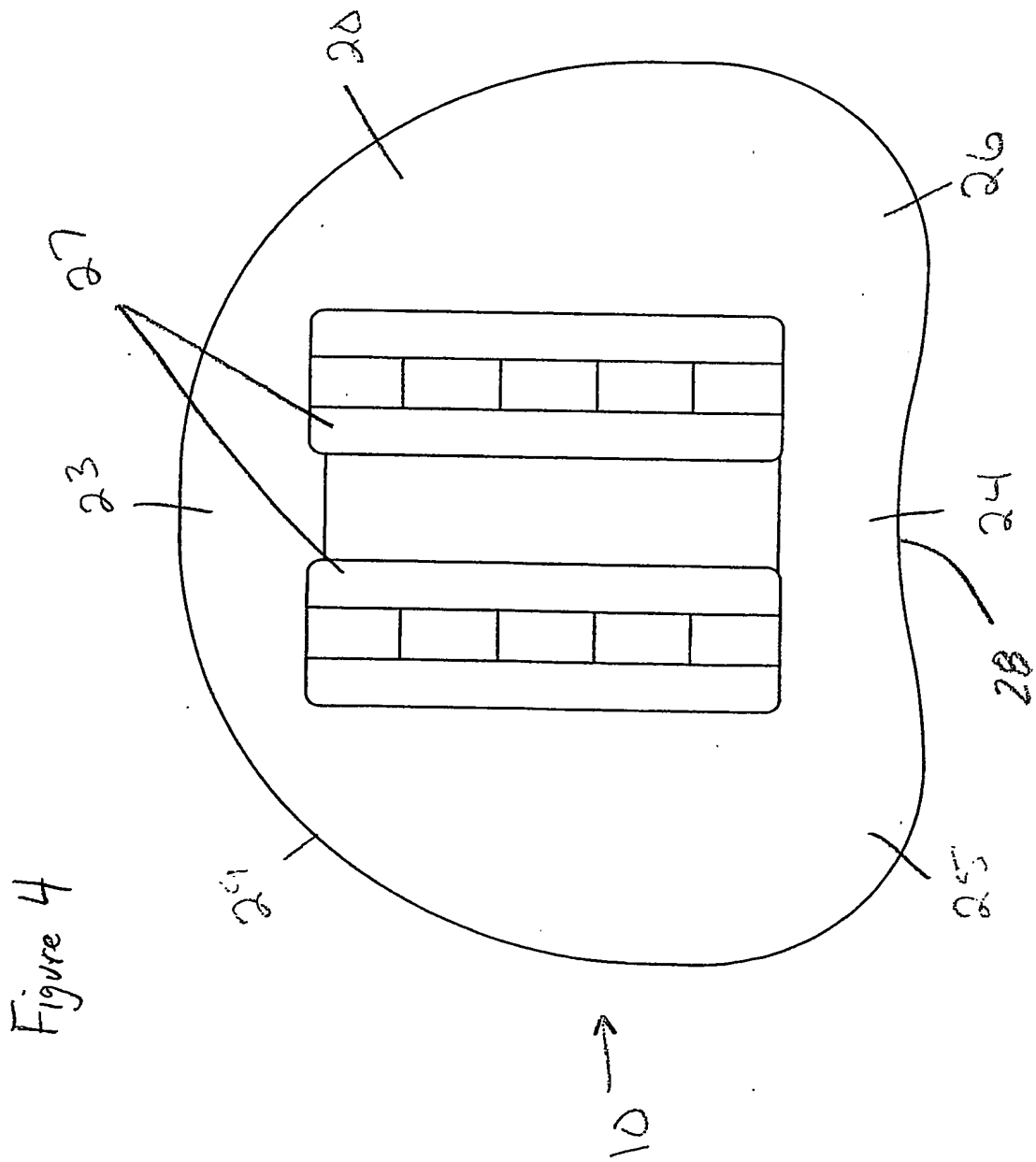

7/29

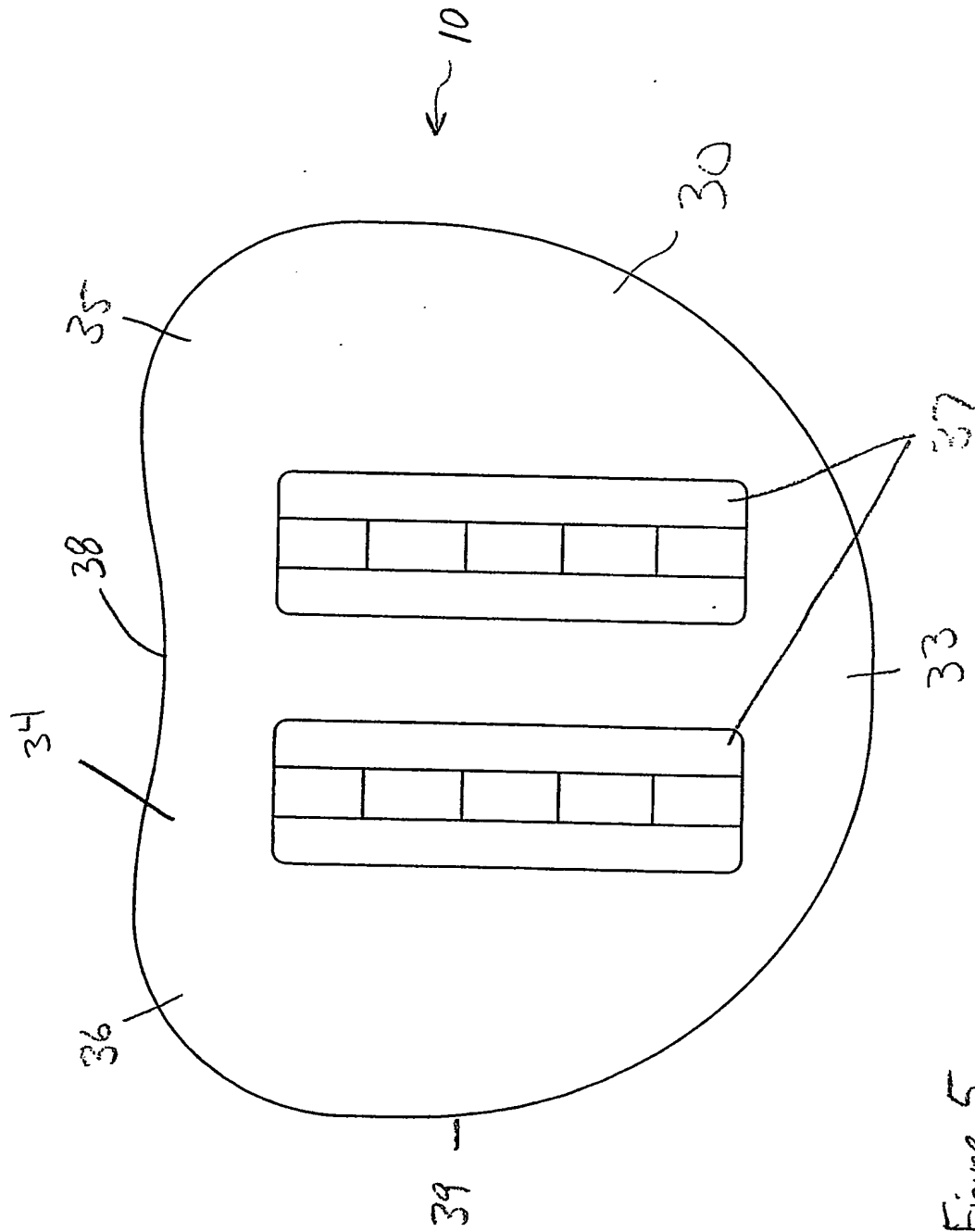

Figure 5

8/29

Figure 6



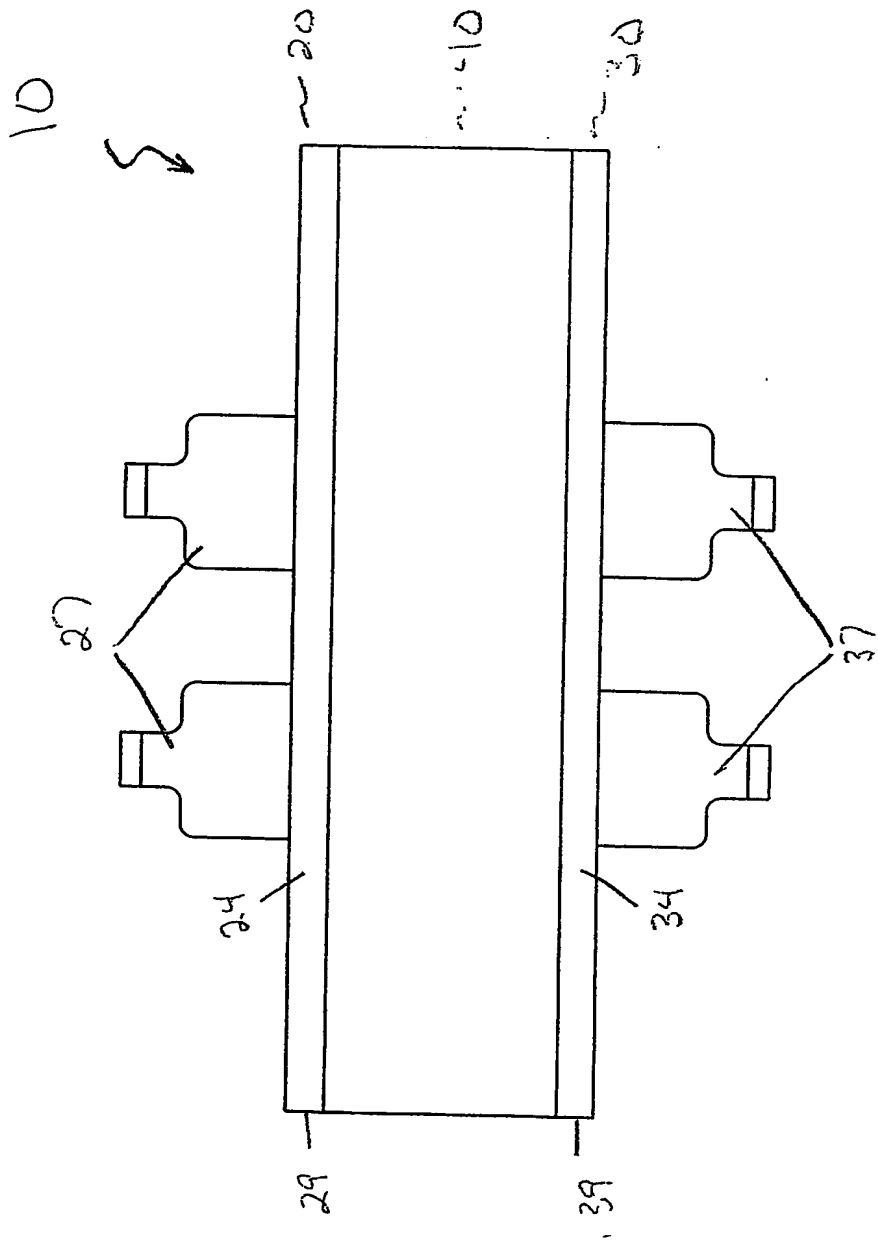

9/29

Figure 7



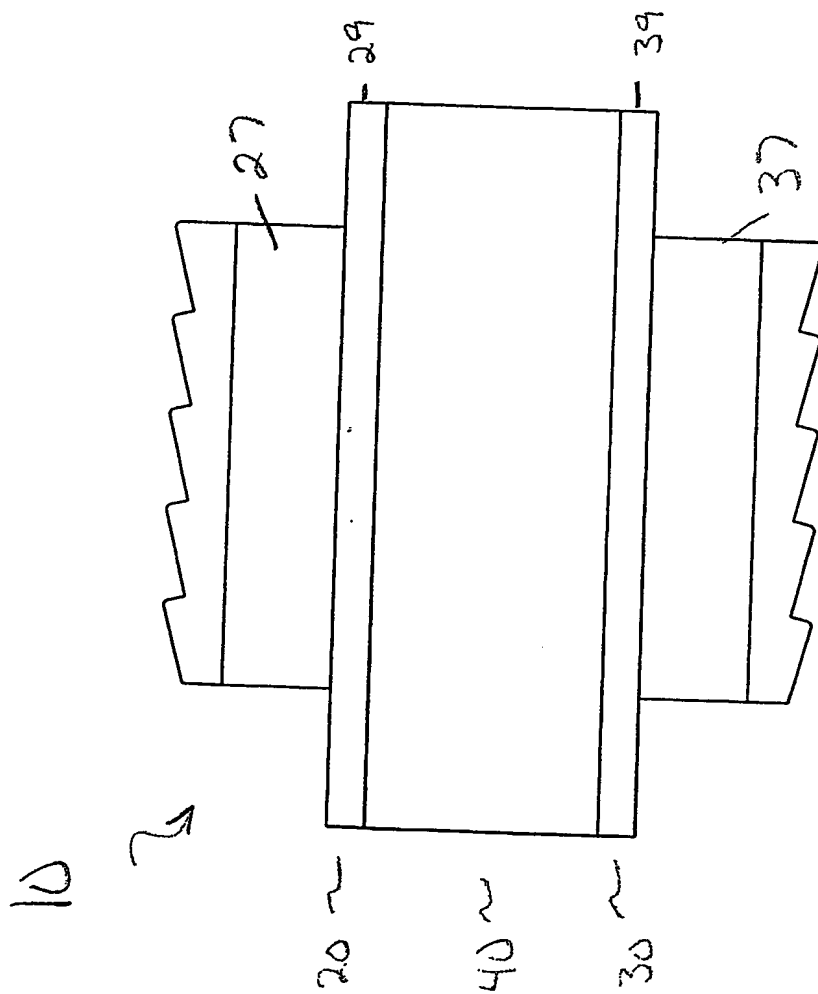

10/29

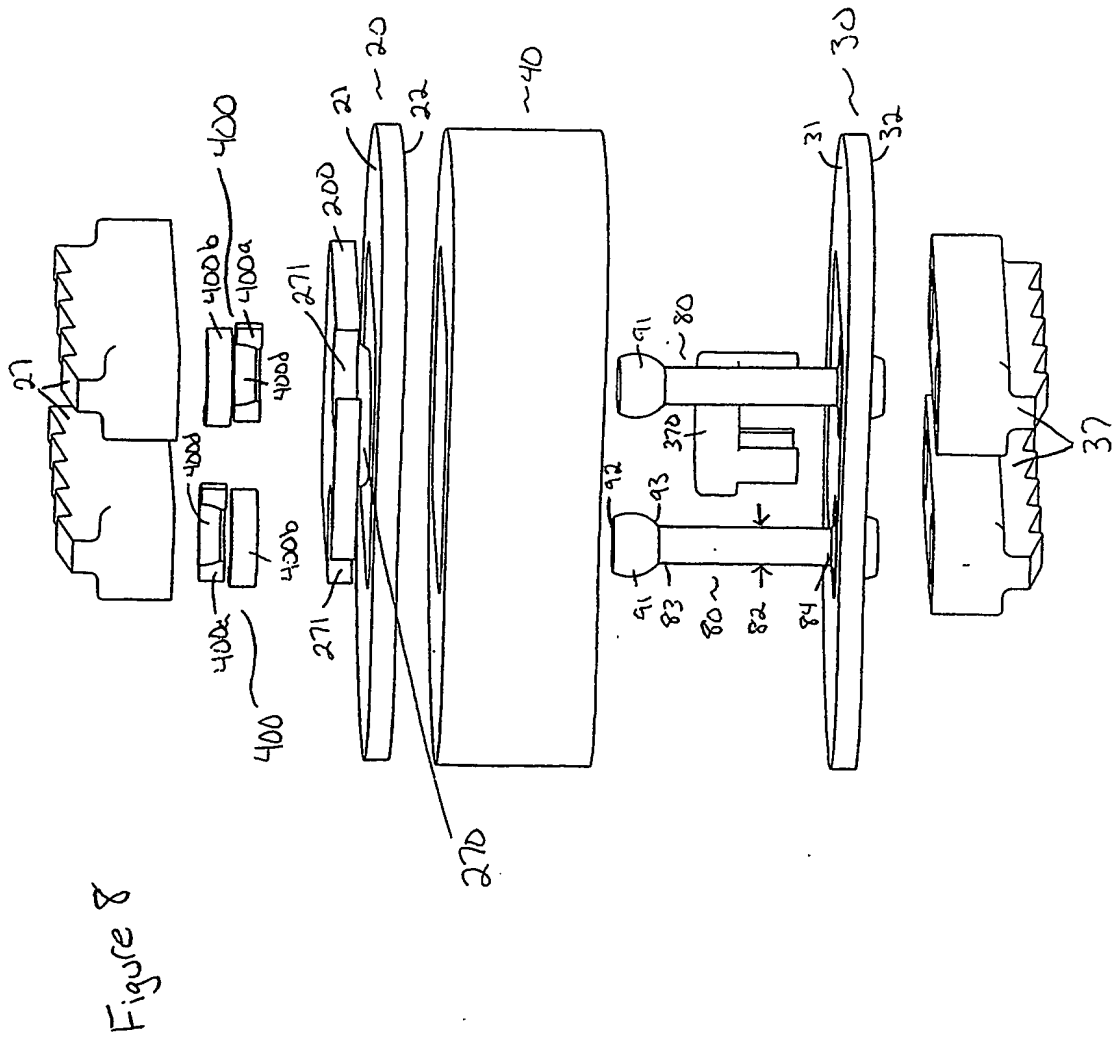

Figure 9



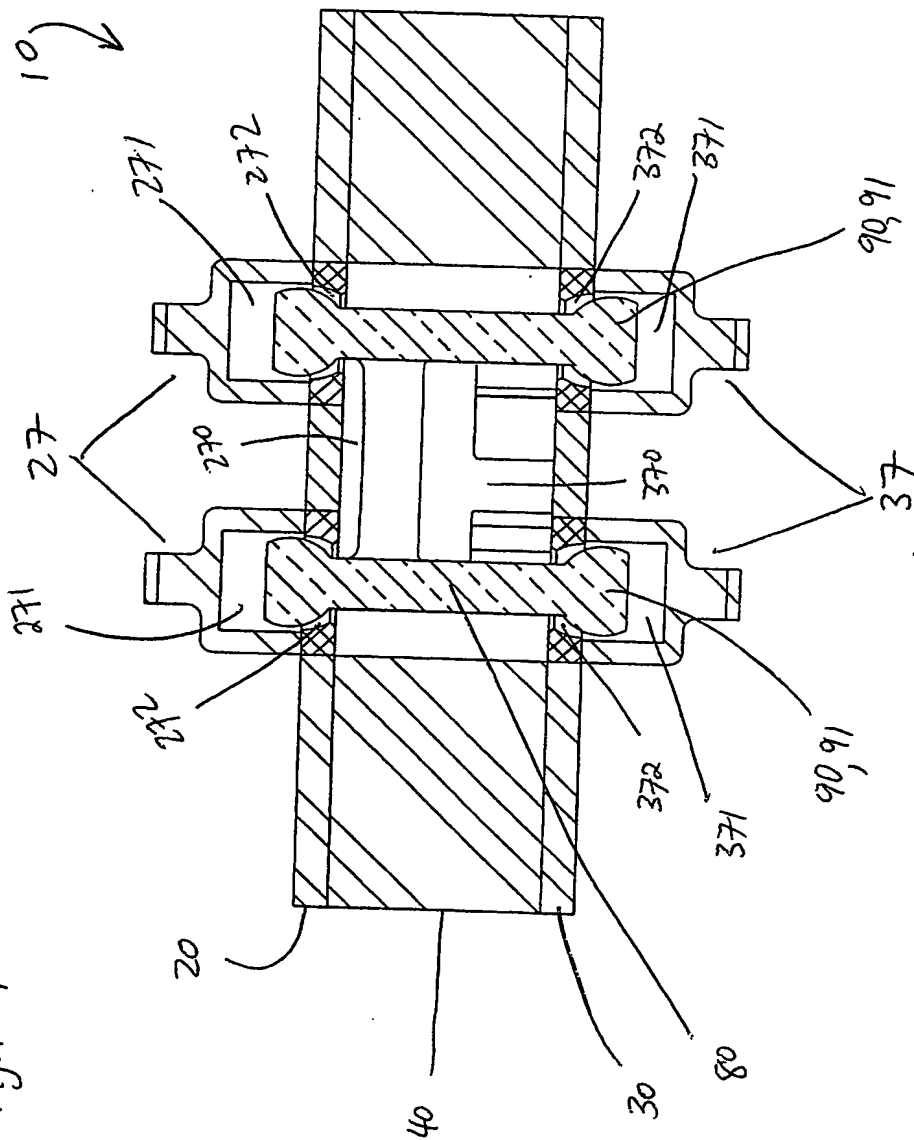

12/29

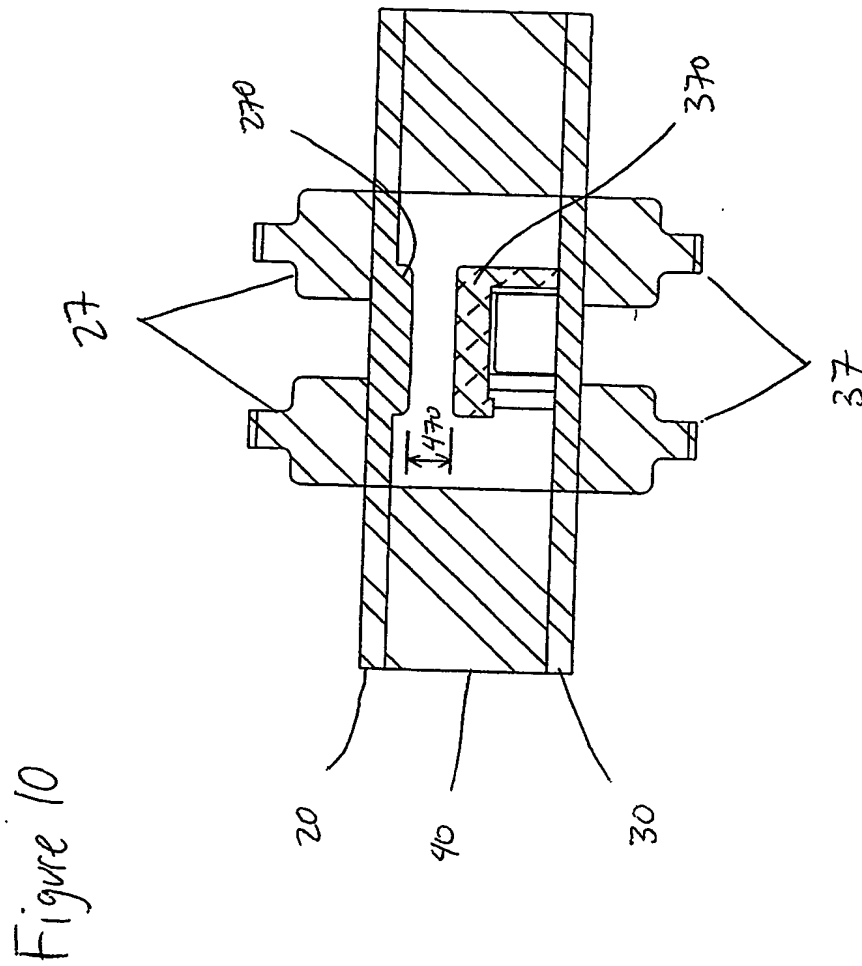

Figure 11

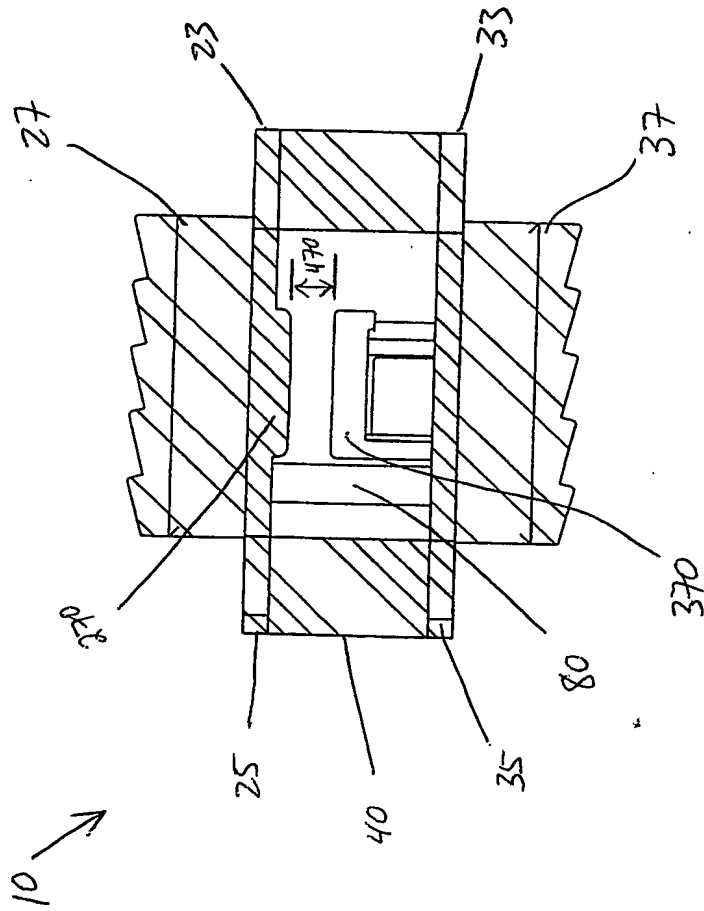

Figure 12

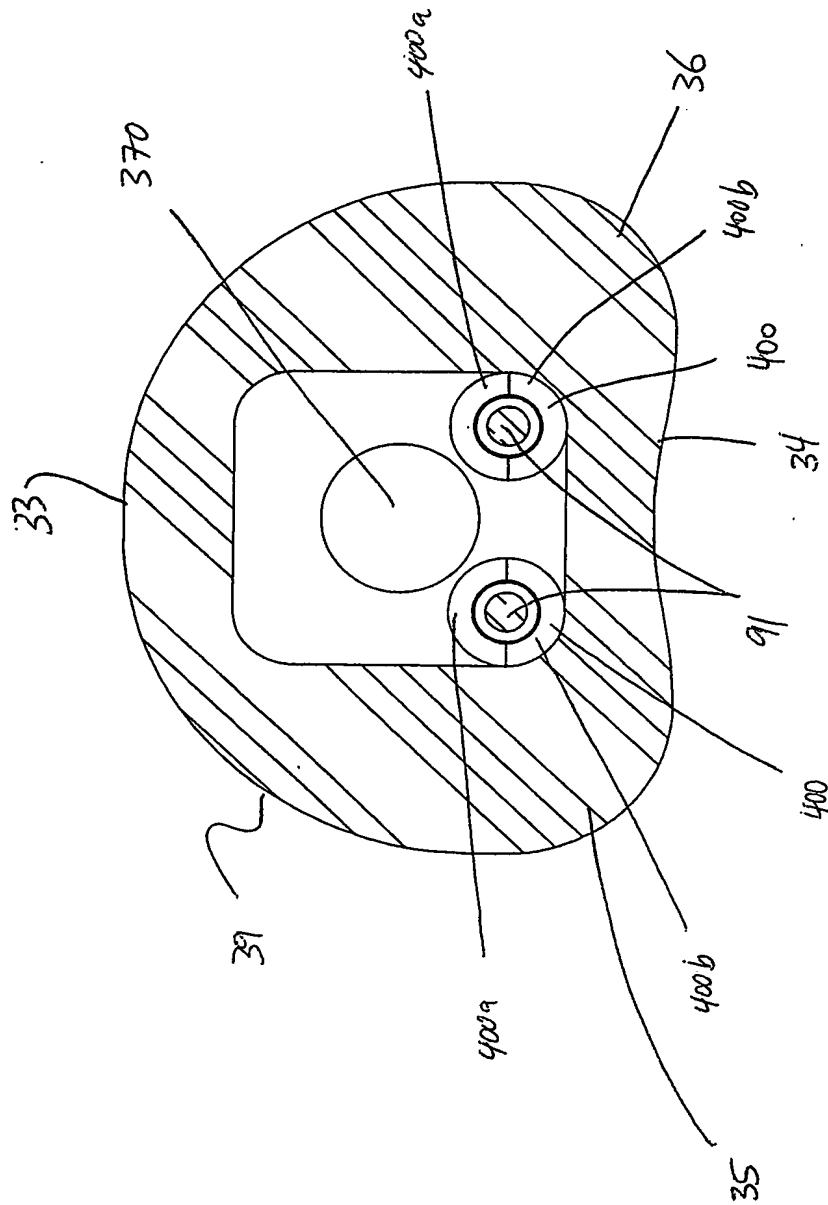

Figure 13





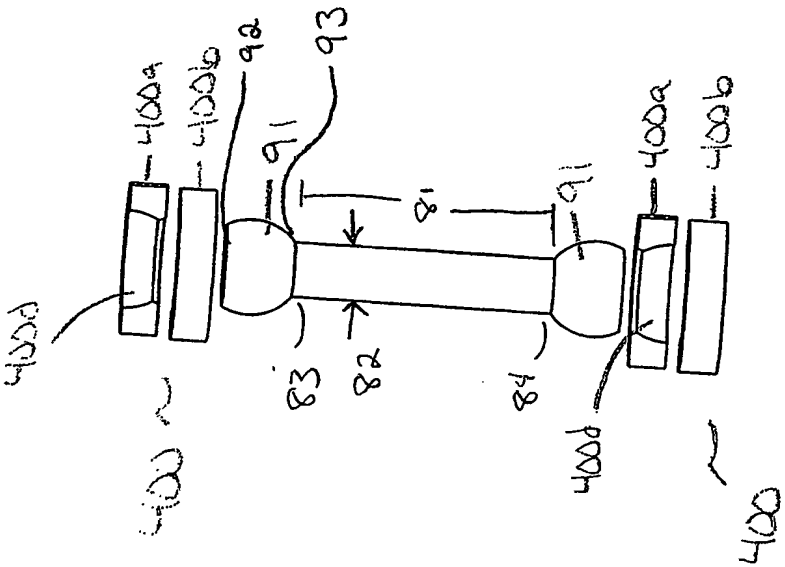

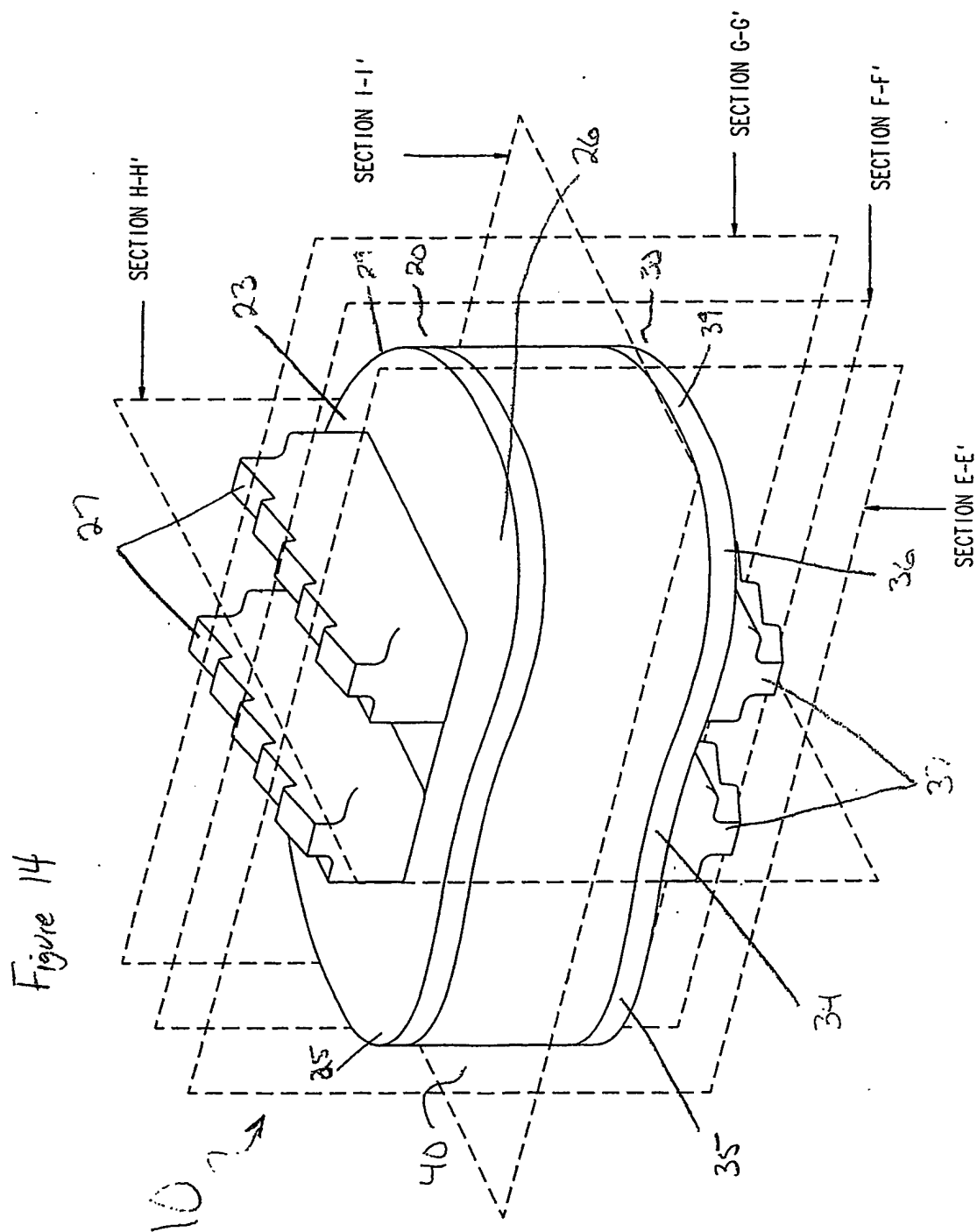

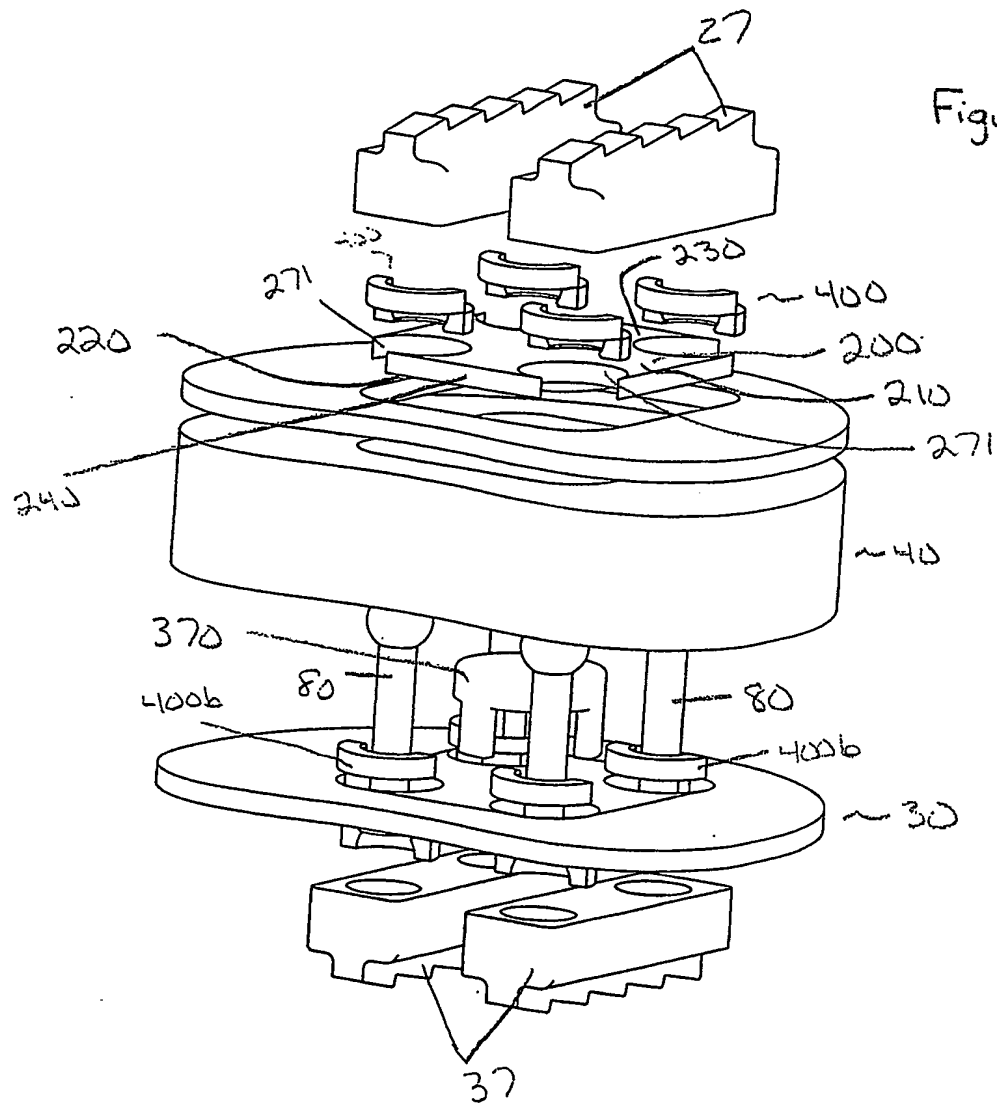

Figure 15

Figure 16



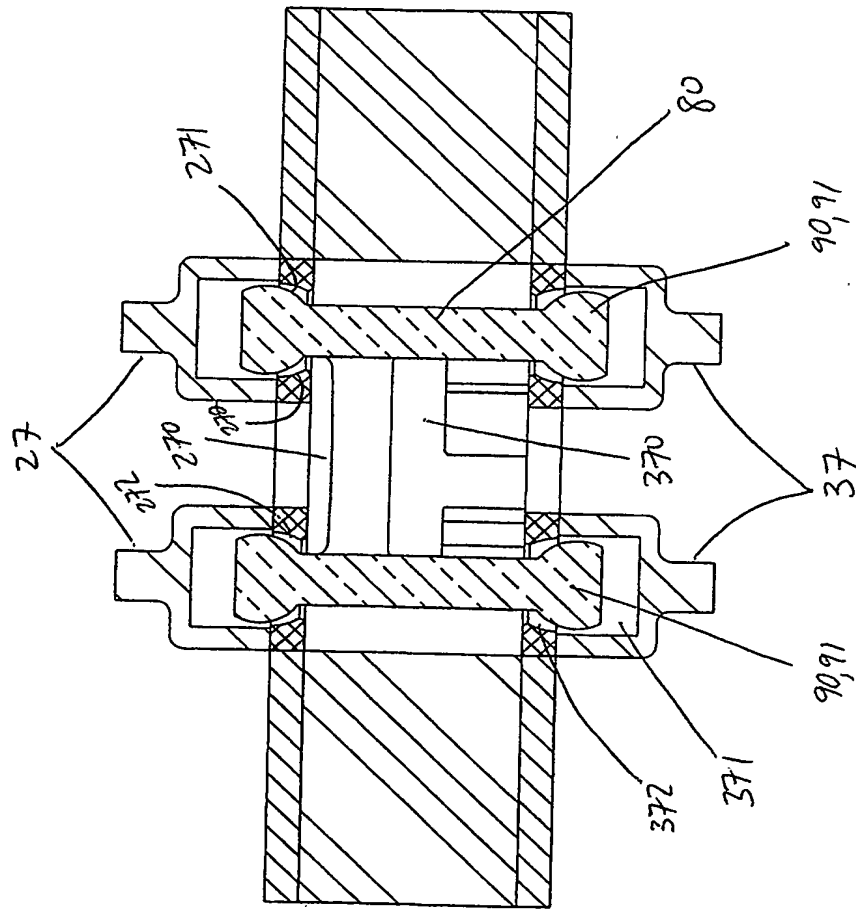

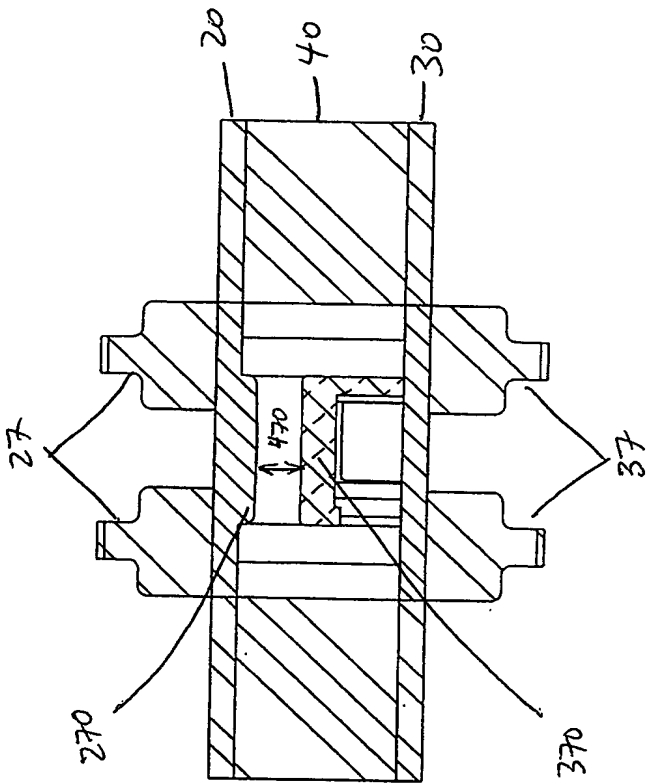

Figure 17

10 ↗

Figure 18

10 ↘

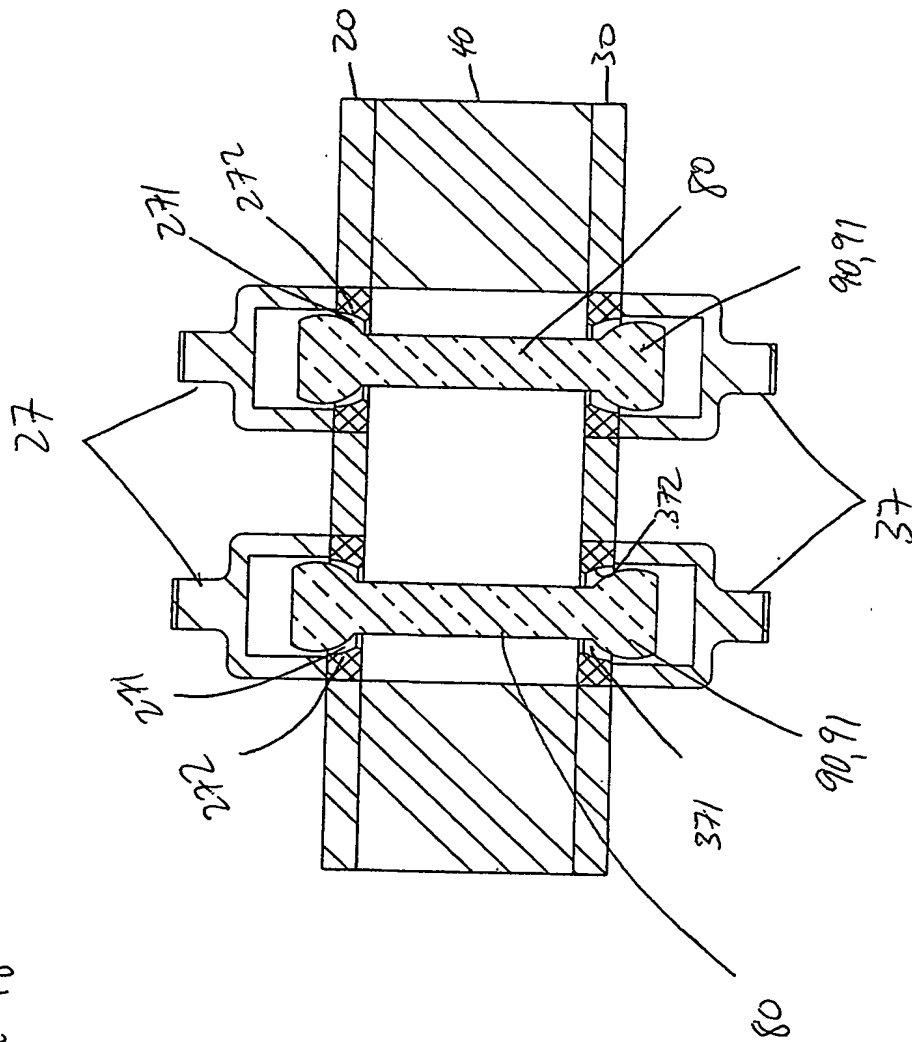

Figure 19

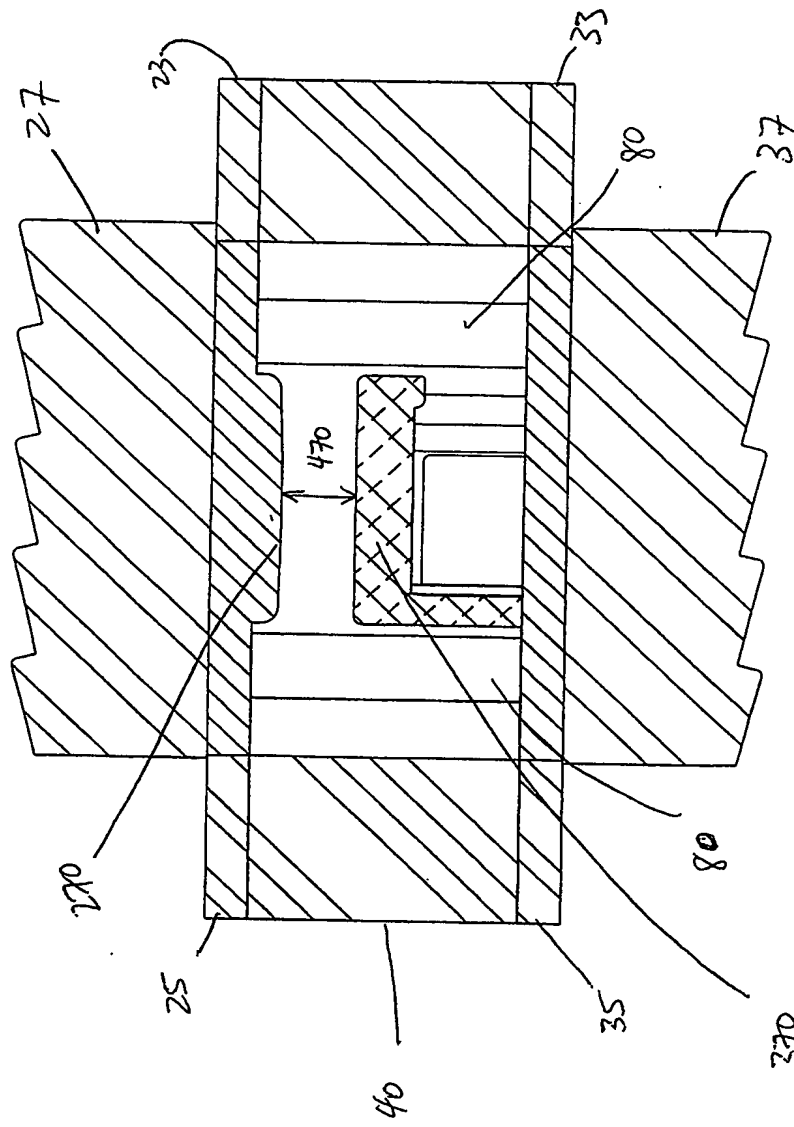

Figure 20





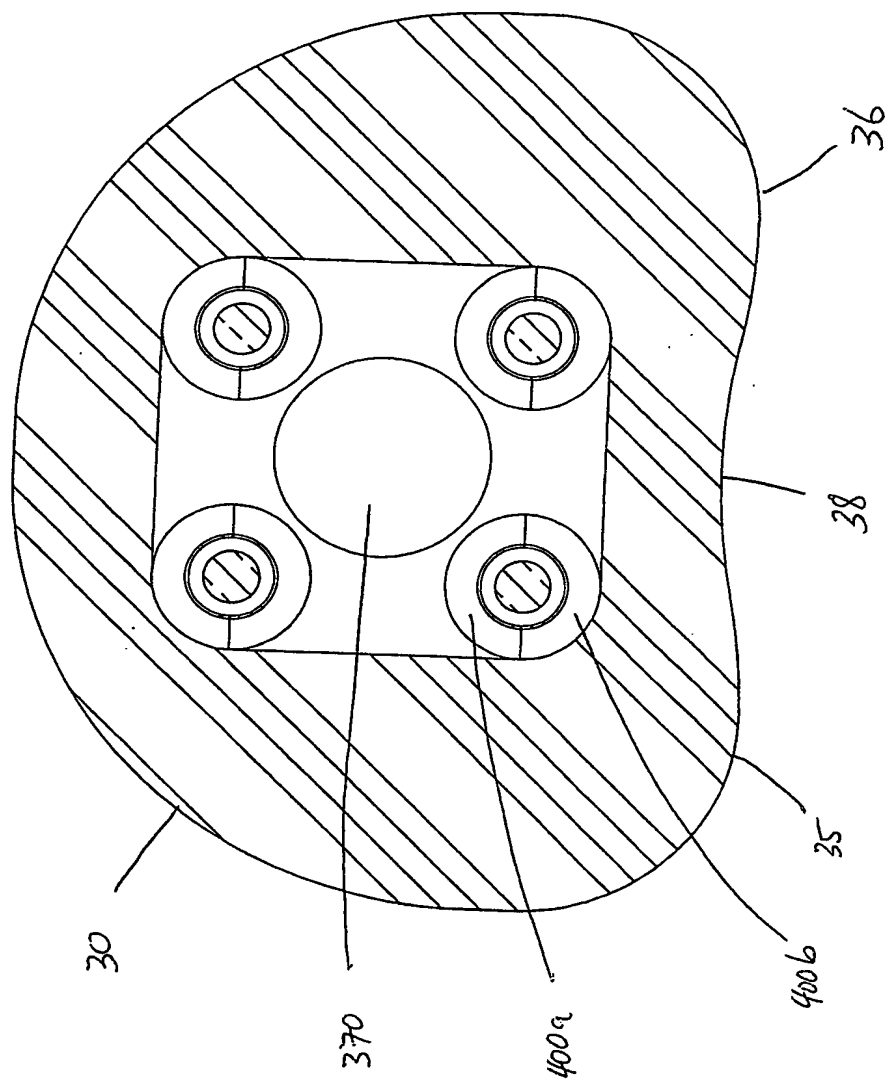

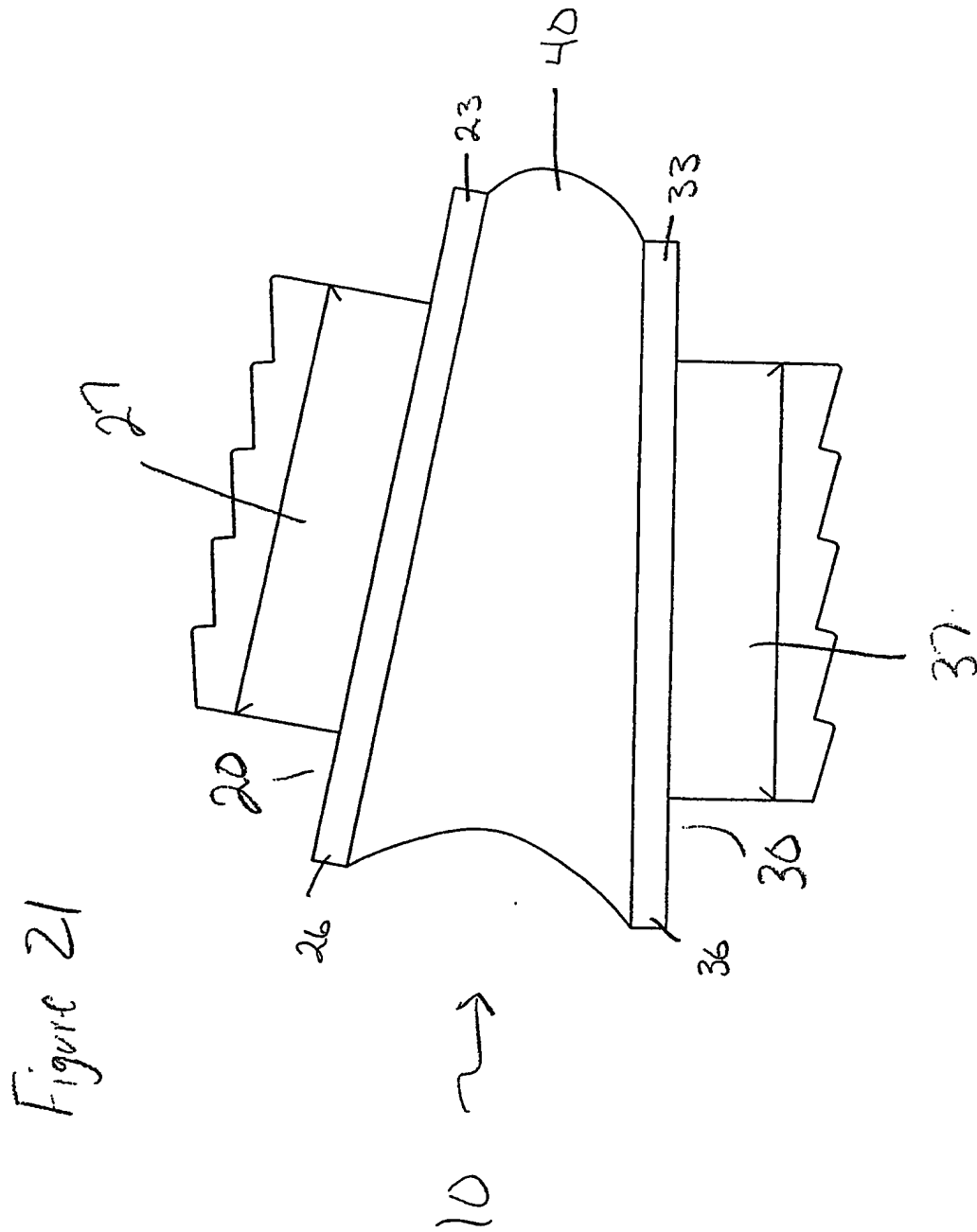

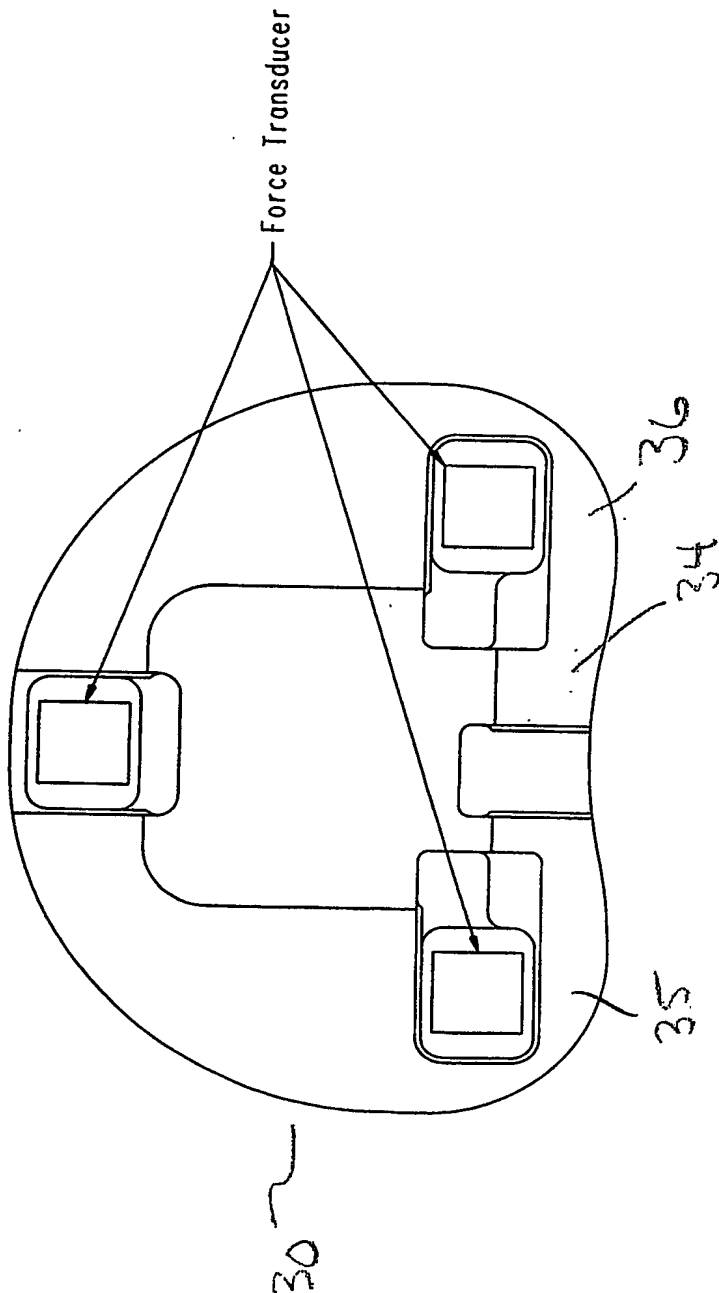

Figure 22

Figure 23



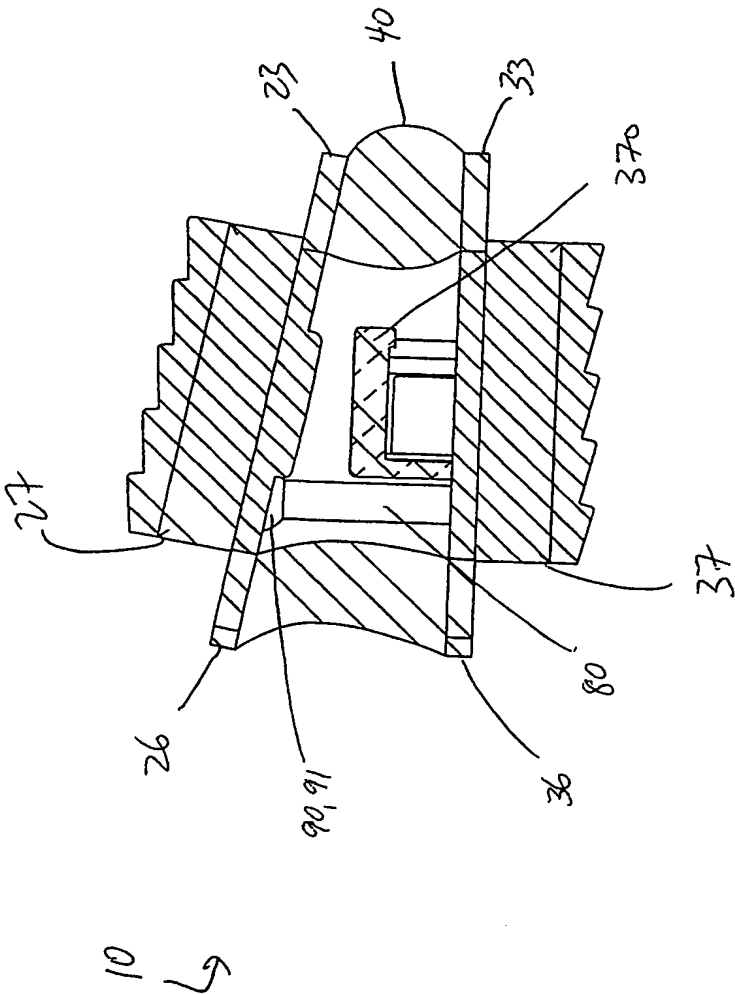

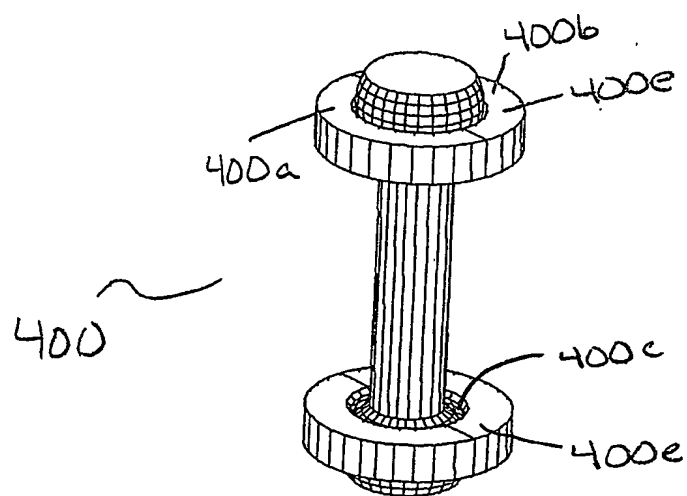

Figure 24

27/29

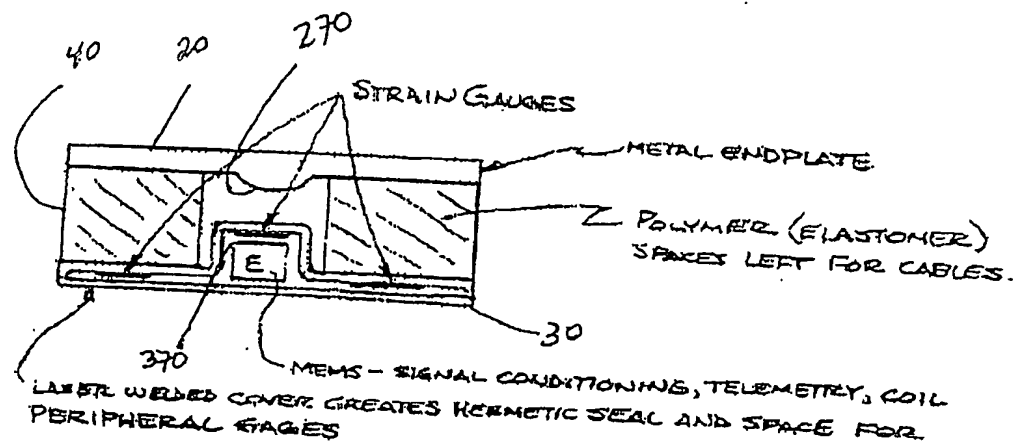

Figure 25

28/29

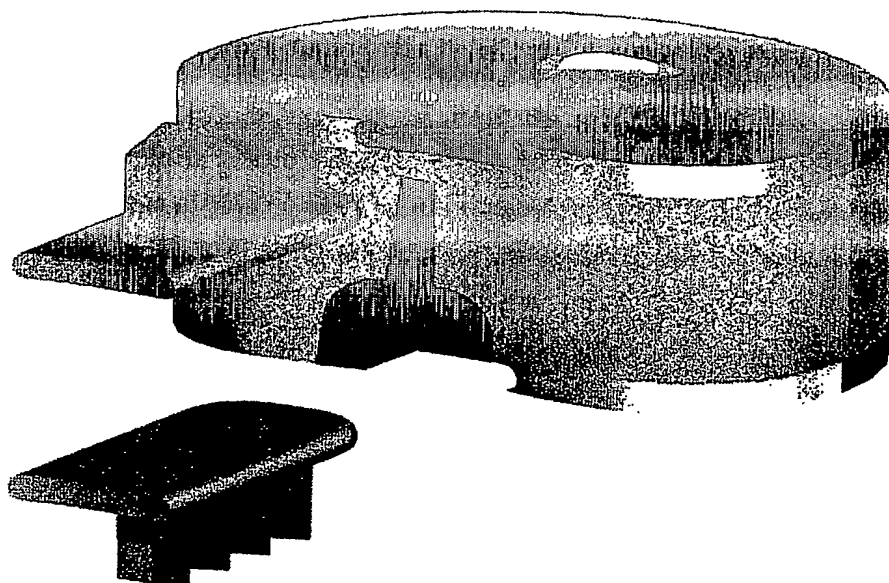

Figure 26

Figure 27

29/29

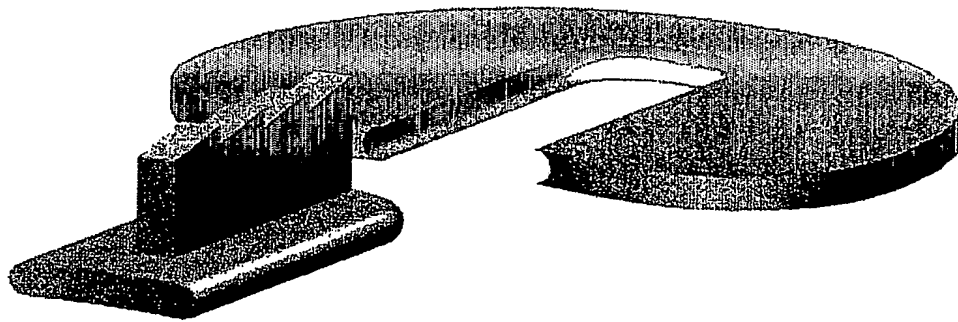

Figure 28

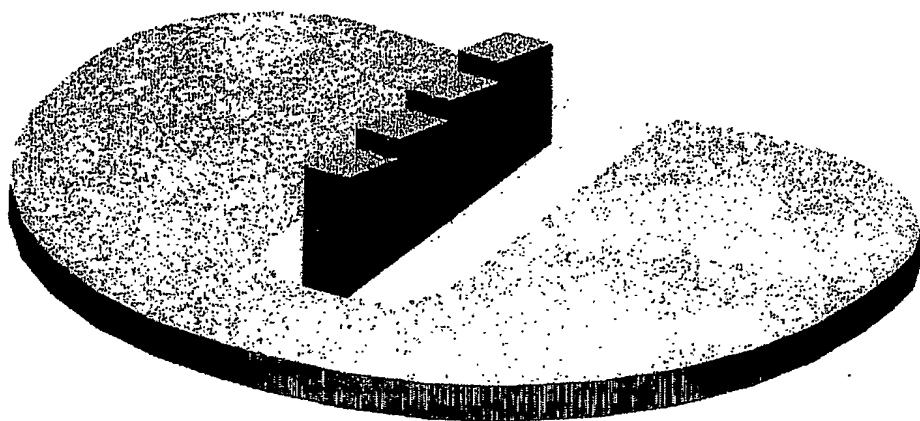

Figure 29